

THE HORSE

Dissected Model

showing

THE INTERNAL STRUCTURE



LONDON THE GRESHAM PUBLISHING COMPANY

Sp coll 2946

Glasgow
University Library



~~GLASGOW
UNIVERSITY
LIBRARY~~

GLASGOW
UNIVERSITY
LIBRARY

Glasgow University Library

22 NOV 1988

22 NOV 1988

GUL 68.18

EXPLANATIONS FOR THE MODEL "THE SKELETON OF THE HORSE"

- | | | |
|--------------------------------------|--|---|
| 1. Superior maxillary or upper jaw. | 23. The caudal vertebræ (18-20). | 36. The pastern joint. |
| 2. Inferior maxillary or lower jaw. | 24. The sternum or breast-bone. | 37. The lower and smaller pastern-bone. |
| 3. Occipital bone. | 25. The scapula or shoulder-blade. | 38. The coffin joint. |
| 4. Frontal bone. | 26. The shoulder joint. | 39. The coffin-bone. |
| 5. Nasal bone. | 27. The humerus. | 40. The haunch. |
| 6. Molar teeth. | 28. The elbow joint. | 41. The hip joint. |
| 7. Canine teeth. | 29. The radius. | 42. The femur or thigh-bone. |
| 8. Incisor teeth. | 30. The ulna. | 43. The patella or knee-cap. |
| 9-15. The seven cervical vertebræ. | 31. The carpal or knee-bones. | 44. The stifle. |
| 16-17. The eighteen dorsal vertebræ. | 32. The cannon or shank-bone. | 45. The tibia. |
| 18. The true ribs (eight). | 33. The splint-bone. | 46. The fibula. |
| 19. The false ribs (ten). | 34. The fetlock joint. | 47. The tarsus or hock. |
| 20-21. The six lumbar vertebræ. | 35. The upper and larger pastern-bone. | 48. The os calcis. |
| 22. The sacrum. | | |



Digitized by the Internet Archive
in 2016

<https://archive.org/details/b24932188>

EXPLANATIONS FOR THE MODEL
"DISSECTION OF THE HEAD AND BODY"

1. Brain:
 - a.* Cerebrum.
 - b.* Cerebellum.
 - c.* Medulla oblongata.
2. Spinal cord.
3. Tongue.
4. Pharynx.
5. Œsophagus.
6. Diaphragm, anterior aspect.
- 6a. Diaphragm, posterior aspect
7. Stomach.
8. Duodenum.
- 9, 9. Jejunum and ileum.
10. Cæcum.
11. Double colon:
 - a.* First portion.
 - b.* Suprasternal flexure.
 - c.* Second portion.
 - d.* Pelvic flexure.
 - e.* Third portion.
 - f.* Diaphragmatic flexure.
 - g.* Fourth portion.
12. Small colon.

13. Rectum.
14. Anus.
15. Liver.
16. Pancreas.
17. Spleen.
18. Kidney:
 - a, a.* Pelvis.
- 19, 19. Ureters.
20. Bladder.
21. Urethra.
22. Penis.
23. Spermatic cord.
24. Testicle.
25. Spermatic duct.
- 26, 26. Vesiculæ seminales.
27. Larynx.
28. Trachea.
- 29, 29. Lungs cut open, showing
 bronchial tubes.
30. Lungs.

31. Heart:
 - a.* Left auricle.
 - b.* Left ventricle.
 - c.* Right auricle.
 - d.* Right ventricle.
 - e.* Left auriculo ventricular or mitral valve.
 - f.* Right auriculo ventricular or tricuspid valve.
 - g, g.* Cordæ tendinæ or tendinous cords.
32. Aorta.
33. Posterior aorta.
34. Anterior aorta.
35. Pulmonary artery.
36. Posterior vena cava.
37. Cervical vertebræ.
38. Dorsal vertebræ.
- 39, 39. Lumbar vertebræ.
40. Sacrum.
- 41, 41. Coccygeal vertebræ.
- 42, 42. Ligamentum nuchæ.
43. Septum nasi.
44. True ribs.
45. False ribs.
46. Intercostal muscles.
47. Sternum or breast bone.
48. Floor of pelvis.

I.



EXPLANATIONS FOR THE MODE
DISSECTION OF THE HEAD





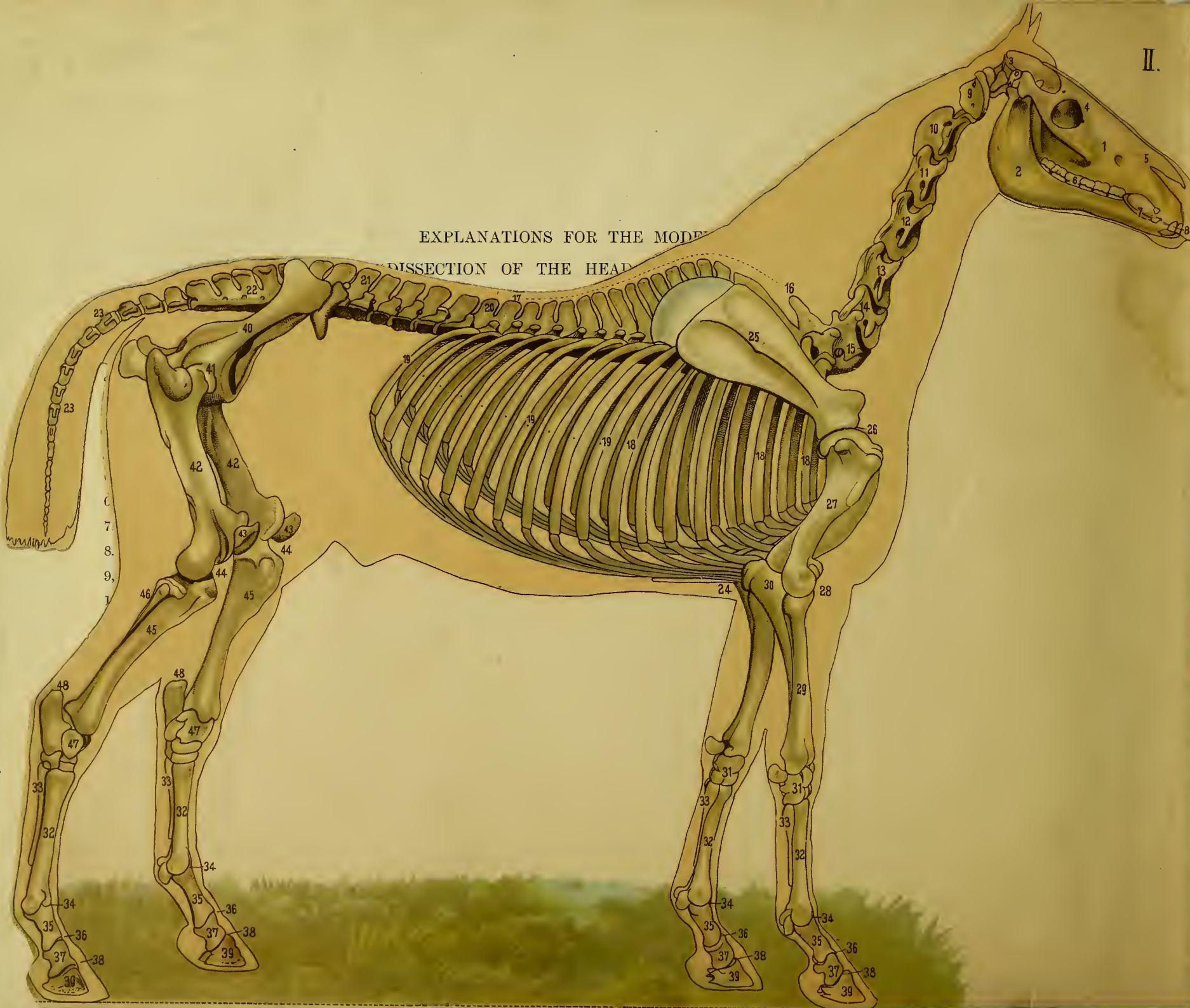

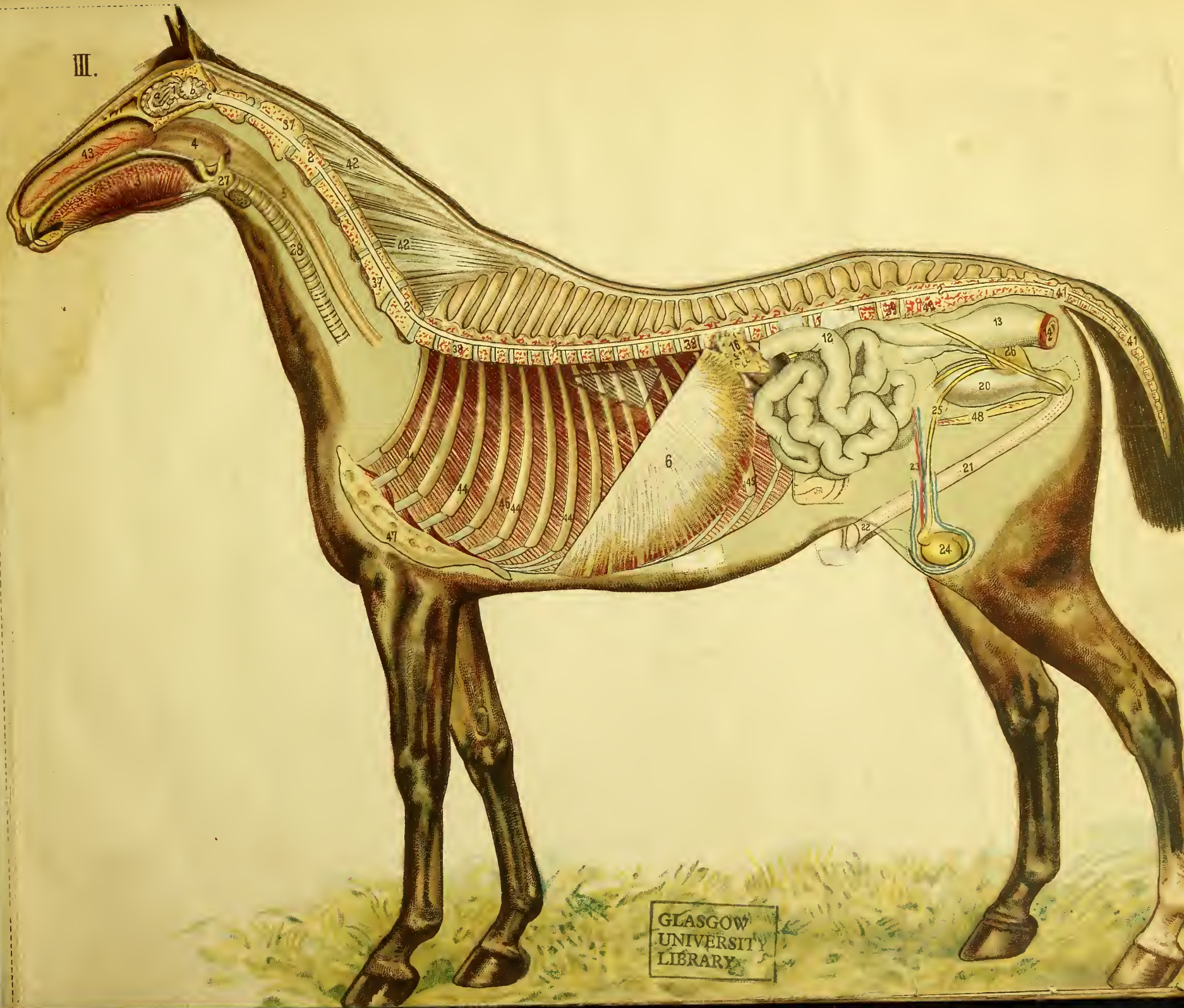

GLASGOW
UNIVERSITY
LIBRARY

